

Le crâne foetal et les sutures osseuses en échographie

Dr. Jean-Philippe Bault
Plateforme Lumière Necker,
CPDP Poissy St-Germain, les Mureaux

Dr. Jean-Marc Levailant
AMP – CHI Créteil – France

Edwige Hurteloup
AMP – CHI Créteil – France

Grégoire Potelle
Voluson France

PRÉNATAL

PLAN SAGITTAL



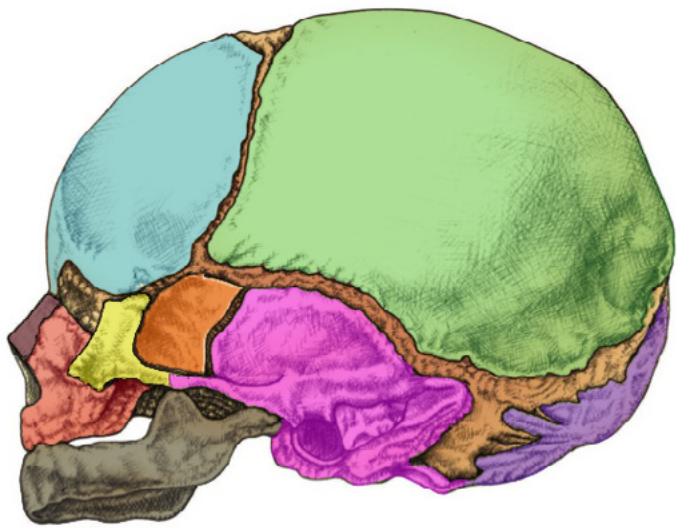

PLAN FRONTAL



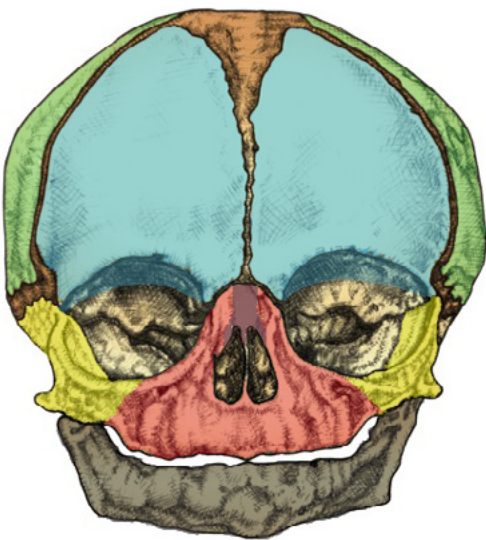

PLAN OCCIPITAL



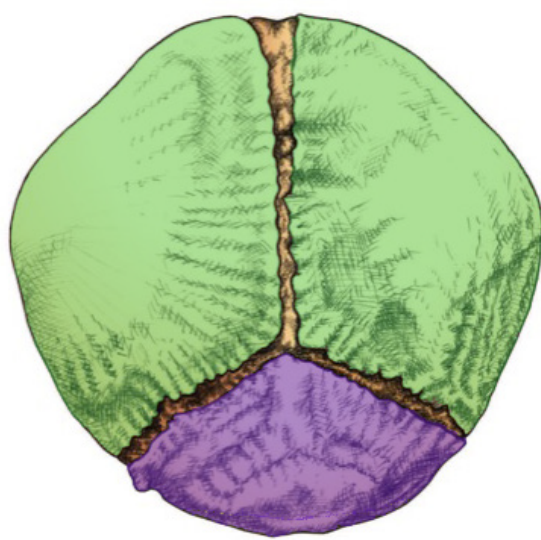

PLAN AXIAL

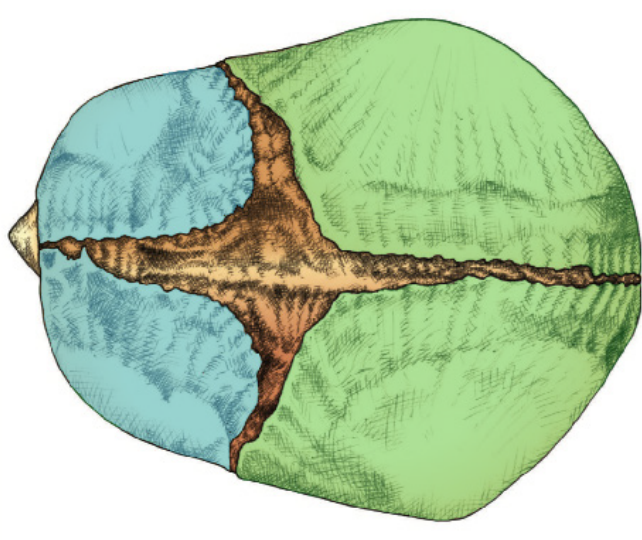

- Os nasal
- Os temporal
- Mandibule

- Os maxillaire
- Os malaire

- Os sphénoïdal
- Os occipital

- Os pariétal
- Os frontal



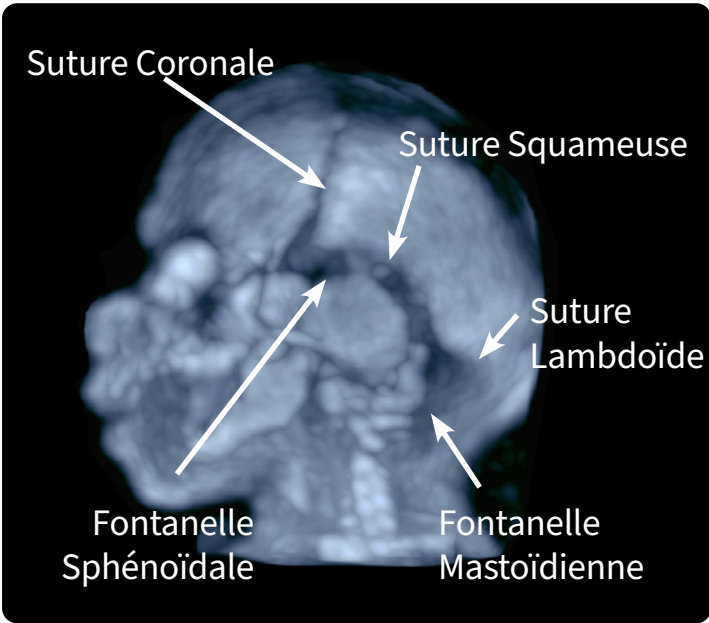

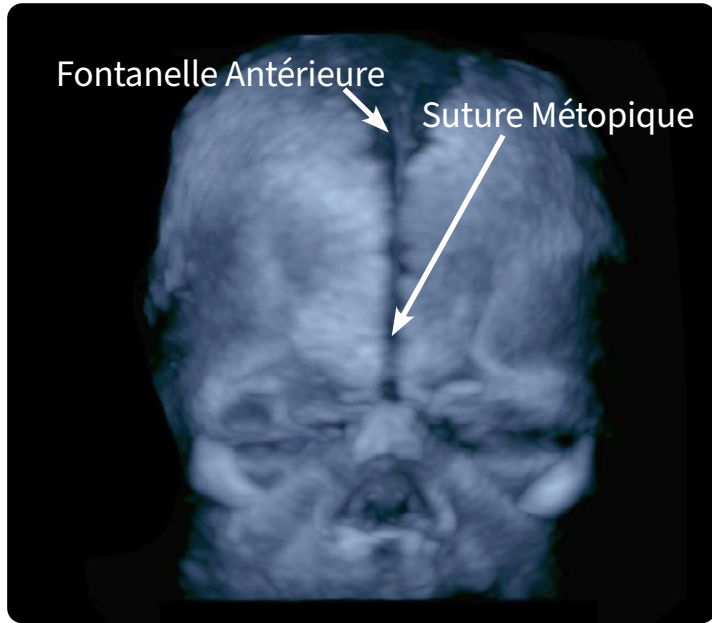

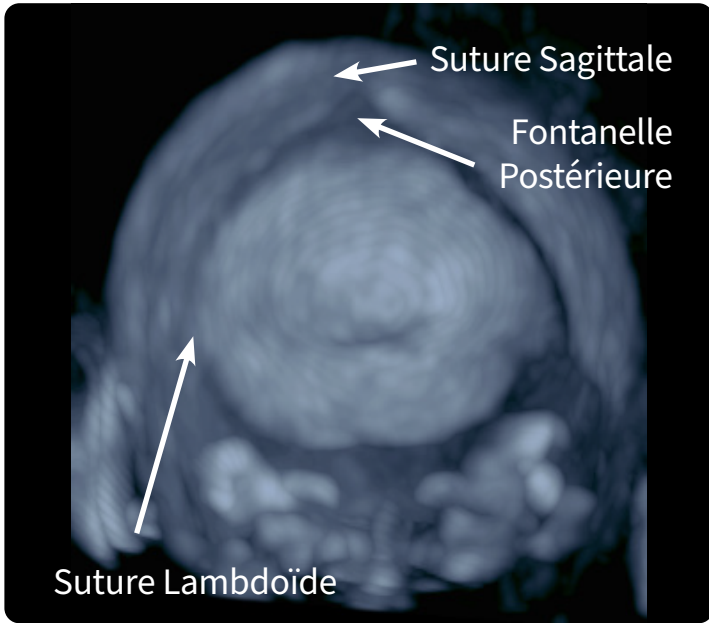

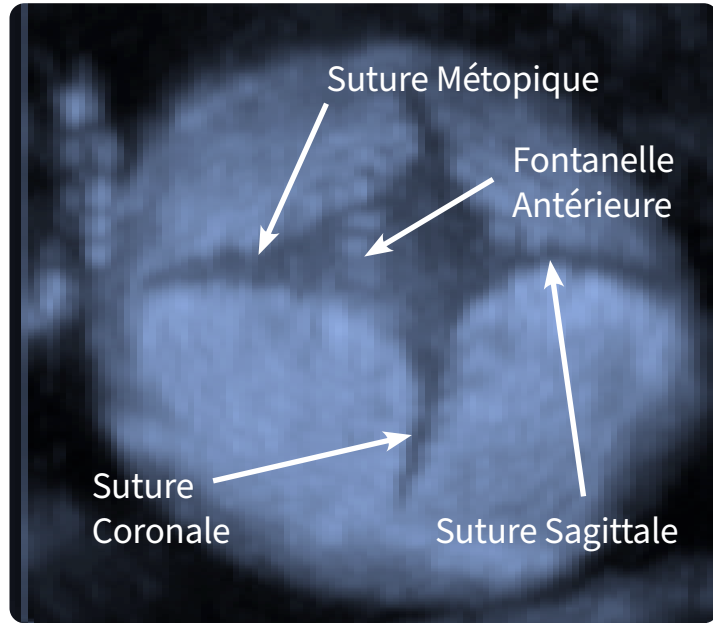

+ d'infos en audio →

