

Le cerveau foetal à 22 et 32 SA

Dr. Jean-Philippe Bault
 Plateforme Lumière Necker, CPDP Poissy St-Germain, les Mureaux
 Grégoire Potelle
 Voluson France



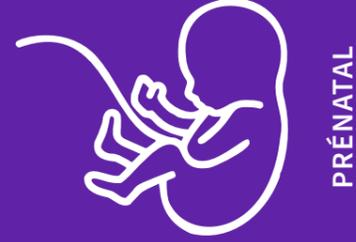

Plan Sagittal

Plan Diamètre Bipariétal

Plan Ventricules Latéraux

Plan Fosse Postérieure

Plan Coronal

22 SA



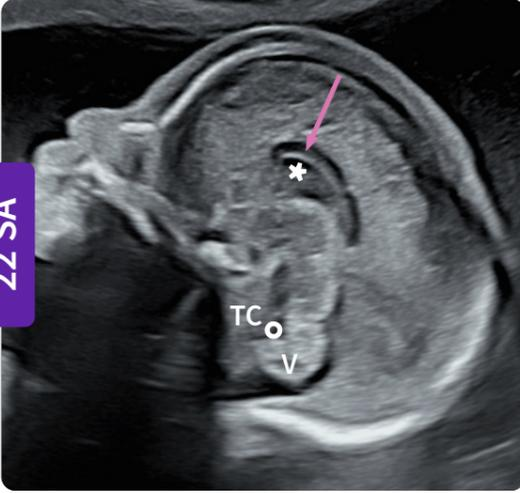

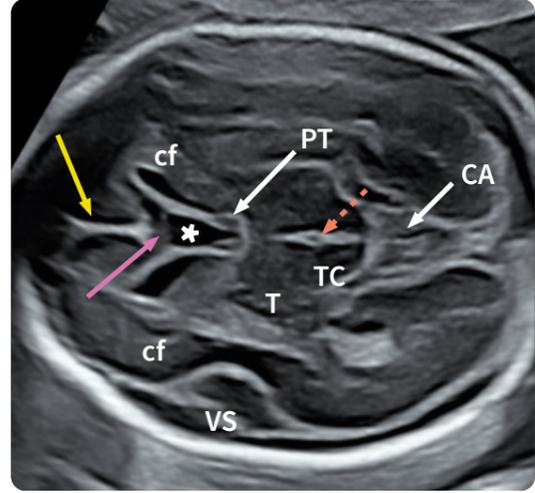

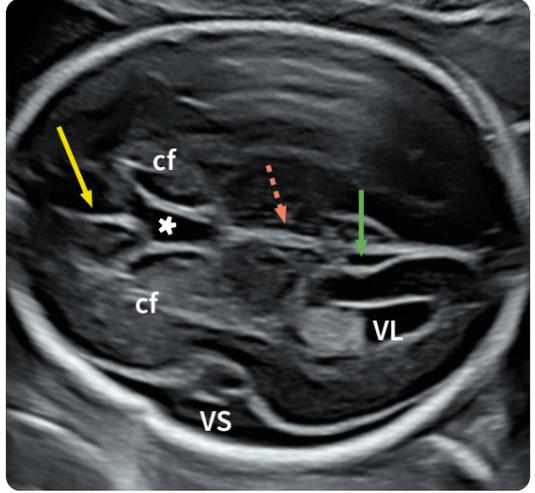

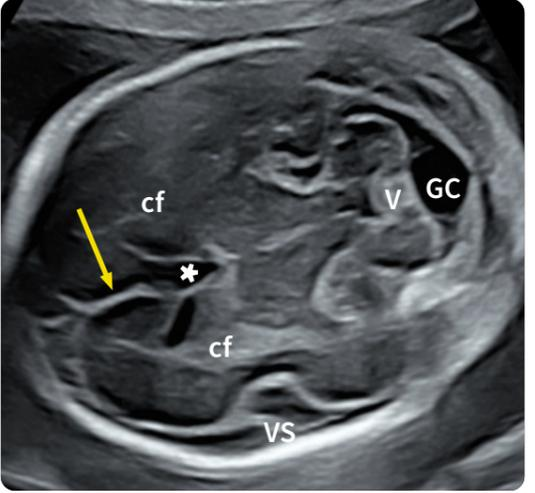

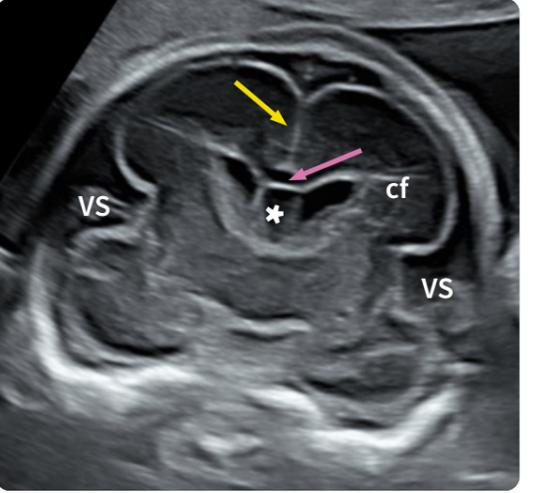

32 SA



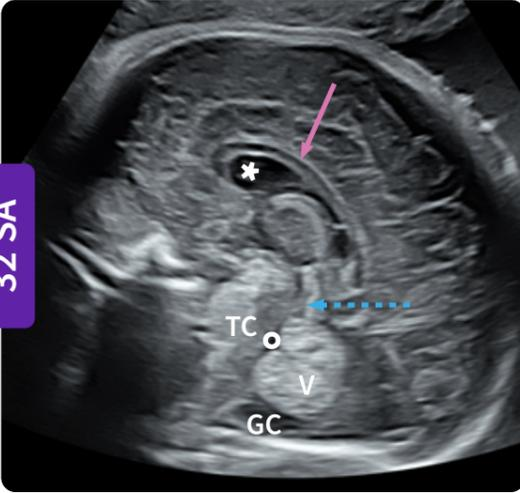

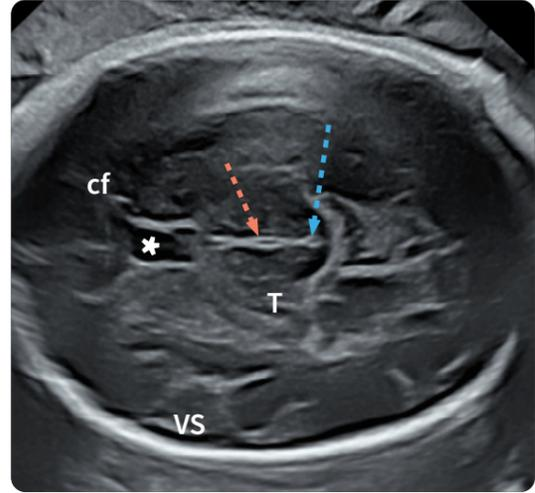

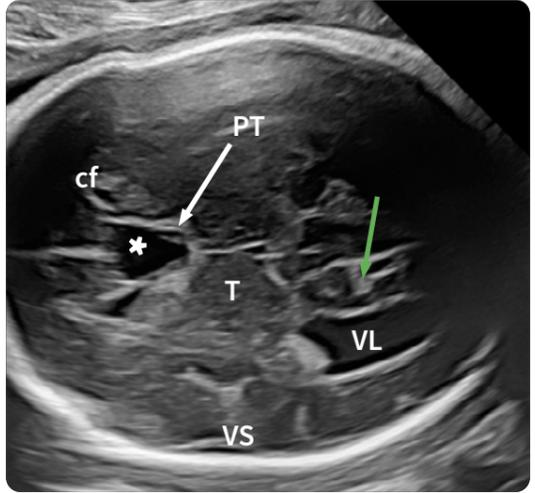

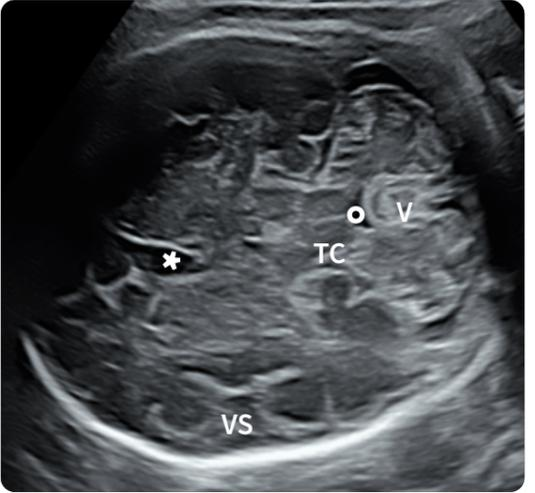

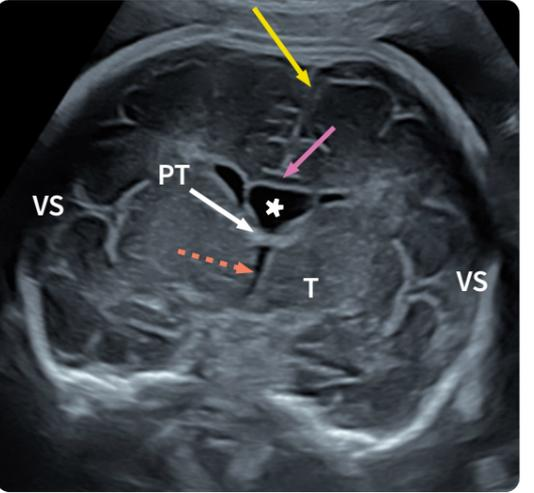

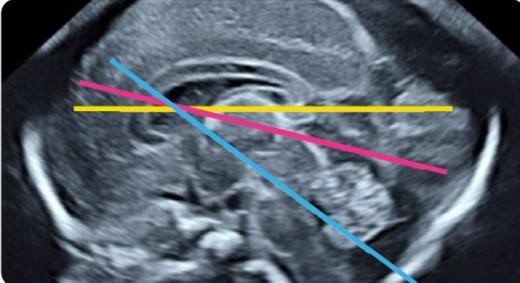

► Plans axiaux

- Plan des ventricules latéraux
- Plan du diamètre bipariétal
- Plan de la fosse postérieure

► Légende

- cf : cornes frontales des ventricules latéraux
- * : cavité du septum pellucidum
- PT : Pilier du trigone
- T : Thalami
- CA : Citerne ambiante
- VS : Vallée sylvienne
- VL : Ventricule latéral
- : Quatrième ventricule
- V : Vermis
- TC : Tronc cérébral
- GC : Grande citerne
- Faux du cerveau
- Corps calleux
- Sillon occipital interne
- Troisième ventricule
- Aqueduc de Sylvius

+ d'infos en audio →

